Biological Response to β -Tricalcium **Phosphate/Calcium Sulfate Synthetic Graft Material: An Experimental Study**

Minas D. Leventis, DDS, MS, PhD,* Peter Fairbairn, BDS,† Ismene Dontas, DVM, PhD,‡ Gregory Faratzis, MD, DDS, MS, PhD, & Konstantinos D. Valavanis, DDS, II Lubna Khaldi, MD, PhD, P George Kostakis, MD, DDS, MS, PhD,* and Efstathios Eleftheriadis, MD, DDS, PhD#

linical and experimental studies have shown that tooth extraction inevitably leads to atrophic changes of the alveolar ridge.^{1,2} An average of 40% to 60% of original height and width is expected to be lost, with the greatest loss occurring within the initial 3 months.^{1,3} This may render difficult, or sometimes impossible, subsequent rehabilitation with dental implants as the residual bone volume may be insufficient for the placement of an implant in an ideal 3-dimensional position.

The most predictable way to maintain the alveolar bone and the architecture of the residual ridge is preservation at the time of tooth extraction by grafting the postextraction socket with a bone grafting material⁴ (socket grafting) or immediate implant placement

Reprint requests and correspondence to: Minas D. Leventis, DDS, MS, PhD, Department of Oral and Maxillofacial Surgery, Dental School, University of Athens, 2 Thivon Street, 115 27 Athens, Greece, Phone: +30-6937391769, Fax: +30-2106424400, E-mail: mlevent@dent.uoa.gr

ISSN 1056-6163/14/02301-037 Implant Dentistry Volume 23 • Number 1 Copyright © 2013 by Lippincott Williams & Wilkins

Purpose: The aim of this study was to evaluate the effect of a biphasic synthetic bone graft material composed of β -tricalcium phosphate (β -TCP) and calcium sulfate (CS) in 12 New Zealand rabbits.

Materials and Methods: A circular bicortical critical-size cranial defect was created in each of 12 rabbits. The defects were grafted with β -TCP/CS. Animals were euthanized at 3 and 6 weeks. Harvested tissue specimens were evaluated histologically and histo*morphometrically*. **Parameters** associated with new bone formation and graft resorption were measured and calculated. The results were statistically analyzed using the Mann-Whitney test.

Results: Our data demonstrated the biocompatibility of synthetic β-TCP/CS, as no inflammatory response was observed, and no fibrosis was developed between the graft particles and the newly formed bone. Moreover, β -TCP/CS acted as an osteoconductive scaffold that allowed a significant bone regeneration and graft biodegradation with time.

Conclusion: In this animal model, synthetic β -TCP/CS proved to be a biocompatible, osteoconductive, and bioresorbable bone graft substitute. (Implant Dent 2014;23:37-43)

Key Words: β -TCP, calcium osteoconduction, sulfate, synthetic grafts

with or without grafting.⁵ This concept led to the development of many techniques^{3,4,6–8} during the past 2 decades, and today a large number of grafting materials are available. Among bone grafts, autogenous bone is still considered to be the gold standard.⁹ Autografts possess osteogenetic, osteoinductive, and osteoconductive properties, they do not transmit diseases, they do not cause immune reactions, whereas they are gradually absorbed and replaced by newly formed osseous tissue. However, restricted availability, postoperative complications at the donor site, and extended operating time are the drawbacks that limit their scope of application.^{10,11} As an alternative solution, bone grafting substitutes such as allografts, alloplasts, and xenografts are widely used and documented.^{12–18} It is of great clinical importance that these bone substitutes vary in terms of origin, composition, and biological mechanism of function regarding graft resorption and new bone formation, each having its own advantages and disadvantages.

Alloplasts represent a group of synthetic biocompatible bone substitutes that are free of any risk of

Copyright © Lippincott Williams & Wilkins. Unauthorized reproduction of this article is prohibited.

^{*}Clinical Assistant, Department of Oral and Maxillofacial Surgery,

^{*}Clinical Assistant, Department of Oral and Maxillofacial Surgery, Dental School, University of Athens, Greece. Yolisting Professor, Department of Periodontology and Implant Dentistry, School of Dentistry, University of Detroit Mercy, Detroit, MI. *Professor of Experimental Surgical Research, School of Medicine, University of Athens, Athens, Greece. §Maxillofacial Surgeon, Department of Maxillofacial Surgery, Greek Anticancer Institute, St Savvas Hospital, Athens, Greece. [Professor, Department of Oral Surgery, University of Naples Federico II, Naples, Italy.

Pathologist, Laboratory for Research of the Musculoskeletal System "Th. Garofalidis", Medical School, University of Athens, Athens, Greece.

Aurors, Greece. #Associate Professor, Department of Oral and Maxillofacial Surgery, Dental School, University of Athens, Athens, Greece.

transmitting infections or diseases by themselves, and their availability is unlimited.18,19 One of the most promising groups of synthetic bone substitutes are calcium phosphate ceramics, and among them hydroxyapatite (HA) and tricalcium phosphate (TCP) are the most commonly used. Both these materials had been used in the 1970s in dental applications, but there was little real understanding of their properties and great variation in function.²⁰ de Groot,^{21,22} in the 1980s began the search to understand β -TCP more with extensive research into particle size and porosity. Beta TCP has a compressive strength similar to that of cancellous bone and undergoes resorption over a 6 to 18-month period and replacement by newly formed vital bone⁹ dependant on variation in patient physiology. Several clinical and experimental studies have confirmed the osteoconductive potential of β -TCP.^{11,19,23–31} Zhao et al.³² evaluating the molecular mechanisms and cellular events associated with bone formation, bioresorption, regeneration, and healing of β-TCP after its implantation showed that β-TCP enhances bone healing processes and stimulates the coordinated actions of osteoblasts and osteoclasts, leading to bone regeneration.

To further enhance its biological and mechanical performance, B-TCP has been combined with other compounds such as calcium sulfate (CS).^{33,34} CS is of great benefit being bacteriostatic.³⁵ It also increases the porosity of the grafting material by its early resorption, which facilitates the circulation of biological fluids and growth factors. It has been shown that by mixing CS with other bone grafting materials, osteogenesis is accelerated by accomplishing increased calcification and quantity of new bone in a shorter period of time.¹¹ CS acts as a bioabsorbable barrier that prevents epithelial down growth during new bone formation, which makes it ideal for using as an adjunct with other graft materials in guided bone regeneration.³⁶⁻⁴⁰ Moreover, it binds and enhances graft containment, making the mixture more stable and pressure resistant.¹¹ The improved stability throughout the graft material seems to further improve the quality of the bone to be

Table 1. Histomorphometric Parameters					
Parameter	Abbreviation	Units			
Tissue area	TAr	mm ²			
Bone area	BAr	mm ²			
Graft area	GrAr	mm ²			
Fibrous tissue area	FbAr	mm ²			
Osteoid area	OAr	mm ²			
Osteoid perimeter	OPm	mm			
Osteoblast perimeter	ObPm	mm			
Osteoclast perimeter	OcPm	mm			
Number of osteoblasts	NOb	Cardinal number			
Number of osteoclasts	NOc	Cardinal number			
Bone volume/tissue volume	BV/TV	%			
Osteoid volume/bone volume	OV/BV	%			
Graft volume/tissue volume	GrV/TV	%			

The table shows the histomorphometric parameters measured, quantified and calculated, and their abbreviations. These parameters are associated with new bone formation or graft resorption.

regenerated due to reduced micromotion of the material, which may lead to mesenchymal differentiation to fibroblasts instead of osteoblasts.⁴¹

Fortoss Vital (Biocomposites, Staffordshire, United Kingdom) is a biphasic synthetic bone graft consisting of β -TCP in a CS matrix. This novel graft material has an increased negative isoelectric charge [zeta potential charge {ZPC}] in an aqueous solution which has been shown to upregulate the host response by attracting significantly increased presence of positively charged host bone morphogenetic proteins to the site. These in turn result in the increased presence of osteoblasts to the site for improved early bone regeneration.42 In our previous study,⁴³ we suggested that Fortoss Vital possesses osteogenic activity and can support new bone formation in surgically prepared rabbit mandibular osseous defects. Our histological findings demonstrated the gradual resorption of the material and by the end of the 5th week, the osseous cavities grafted with Fortoss Vital were occupied mostly by newly-formed woven bone and in some areas by mature lamellar bone. At this stage, masses of the material were still apparent. These granules seemed to be gradually limited in favor of the ingrowth of bone tissue and by the end of the observation period after 6 weeks, only few residual traces of Fortoss Vital could be detected, whereas most of the material was replaced by creeping lamellar mature bone.

To our knowledge there are no reports of the biologic activity of β -TCP/CS for the treatment of osseous defects using the rabbit cranial model. The aim of this study was to investigate the biocompatibility and the dynamics

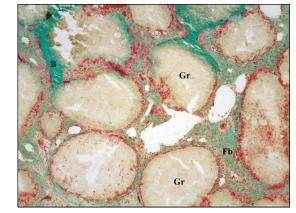

Fig. 1. Representative histologic microphotograph of defect filled with β -TCP/CS at 3 weeks. Goldner's trichrome staining showing newly formed mineralized bone (B), remaining graft particles (Gr), and fibrous connective tissue (Fb). Original magnification $\times 10$.

of resorption and bone replacement of a synthetic bone graft material made up of β -TCP and CS (Fortoss Vital), placed in critical-size cranial bone defects in rabbits.

MATERIALS AND METHODS

Animals

Twelve adult male New Zealand white rabbits, each weighing 3 kg $(\pm 250 \text{ g})$, were used in this study with the approval of the Institutional Animal Care and Use Committee of the Veterinary Department of Athens Prefecture. The animals were fed a balanced rabbit diet and caged individually in a standard manner at the animal research facility "N. S. Christeas", Medical School, University of Athens, Athens, Greece. All animals were allowed 7 days from their arrival to the facility to be acclimatized to their new environment.

Surgical Protocol and Experiment Design

Experimental animals received general anesthesia by orotracheal intubation. A semicircular incision was made in the skin over the top of the cranial vault, and a cutaneous-periosteal flap was raised and reflected. A 15-mm bicortical⁴⁴ circular critical-size defect was prepared in the calvaria of the rabbits with a round bur under copious irrigation. The use of the round bur preserved the dura mater, which is strong enough to prevent a prolapse of brain tissue into the osseous defect.45 The defects were grafted with β-TCP/CS (Fortoss Vital). The soft tissues were then sutured in layers. Each experimental animal received antibiotics [30 mg/kg of Zinadol every 24 hours {GlaxoWellcome, Athens, Greece]] and analgesics (15 mg/kg of Depon; Bristol-Myers Squibb, Athens, Greece) for 2 days postoperatively. The postoperative course of all animals was uneventful.

Six animals were killed at 3 and 6 weeks postoperatively with an intravenous injection of sodium thiopental (100 mg/kg of Pentothal; Abbott Hellas, Athens, Greece), and the calvaria bones were excised.

Histological and

Histomorphometric Evaluation

The surgically acquired samples were fixed in 10% neutral buffered

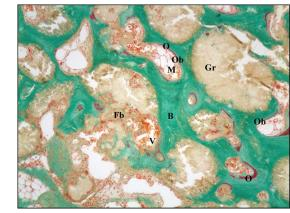

Fig. 2. Representative histologic microphotograph of defect filled with β -TCP/CS at 6 weeks. Goldner's trichrome staining showing newly formed mineralized bone (B), osteoid (O), ream of osteoblasts (Ob), remaining graft particles (Gr), capillary blood vessels (V), marrow (M), and fibrous connective tissue (Fb). Original magnification $\times 10$.

formalin. After that, specimens were placed in alcohol and methyl methacrylate and plasticized by hot polymerization. Finally, nondecalcified sections were obtained and stained with Goldner's trichrome. Sections were first examined histologically using an optical microscope, under blind conditions. The slides were then placed in a semiautomated histomorphometric measurement system. Histological images were digitized, and histomorphometric parameters regarding the percentage of new-formed bone and the percentage of remaining graft material volume were measured, quantified, and calculated on a computer by means of specialized software (Osteomeasure, Interactive measurement system for bone histomorphometry; Osteometrics, Atlanta, GA). The measurements are presented in Table 1.

Statistical Analysis

The first step in analyzing the data was to examine the normal distribution of the data (Kolmogorov-Smirnov test and P-P plots). The Mann-Whitney test was used for groups with data that were not normally distributed. All tests were 2-sided. *P*-values of <0.05 were set as the level of statistical significant difference. All analyses were performed using the SPSS version 16.00 (SPSS Inc., Chicago, IL).

RESULTS

Histological Findings

All sections were examined using an optical microscope under "blind"

Table 2. Comparison of Histomorphometric Parameters at 3 and 6 Weeks	
Postoperatively	

Postoperative	ý		
Parameter	At 3 wk (N = 6)	At 6 wk (N = 6)	P < 0.05
TAr	3.23 (3.23–3.23)	3.23 (3.23–3.23)	NS
BAr	0.85 (0.75–0.95)	1.24 (0.19–1.30)	0.065
GrAr	0.15 (0.14–0.16)	0.05 (0.01–0.10)	0.002
OAr	0.02 (0.02-0.02)	0.09 (0.01–0.21)	0.065
FbAr	0.11 (0.05–0.17)	0.09 (0.03-0.70)	NS
OPm	3.22 (1.70–4.73)	7.63 (0.61–17.89)	0.065
ObPm	4.08 (0.63-7.52)	3.74 (1.25–6.82)	NS
OcPm	1.92 (0.80–3.03)	3.68 (1.86–5.10)	NS
NOb	313.00 (41.0–585.0)	254.00 (98.0-475.0)	NS
NOc	39.50 (17.0–62.0)	73.50 (38.0–98.0)	0.015
BV/TV	26.28 (23.12–29.44)	38.47 (5.98–40.23)	0.065
OV/TV	0.59 (0.56–0.63)	2.70 (0.19–6.37)	0.065
GrV/TV	4.54 (4.25–4.84)	1.67 (0.20–2.97)	0.002

All values are presented as median (min-max). N indicates number of samples; NS, no statistically significant difference. The table shows statistically significant differences in bone regeneration and graft resorption between the 2 time points of observation.

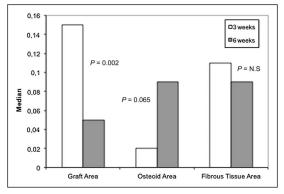

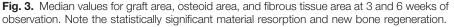

conditions. At 3 weeks after implantation, the sites were dominated by remaining graft granules that appeared as amorphous masses embedded in newly formed fibrous interstitial connective tissue and newly formed lamellar bone. The interstitial connective tissue (provisional matrix) contained numerous mesenchymal cells. In all specimens, no inflammatory response of note was observed (Fig. 1).

At 6 weeks after implantation, the remaining graft material appeared as surrounded by denser newly formed lamellar bone with osteons. At sites marrow, capillary blood vessels, cellular provisional matrix, reams of osteoblasts, and osteoid were apparent. The residual graft particles were readily apparent as bone-encased or incorporated refractile material. In all specimens, no inflammatory response of note was observed (Fig. 2).

Histomorphometric and Statistical Analysis

Histomorphometric analysis and comparison of parameters at 3 and 6 weeks postoperatively are shown at Table 2 and Figure 3. Between time points of observation, there was statistically significant increase for most histomorphometric parameters associated with new bone (BV/TV, OV/TV, BAr, OAr, OPm). However, a decrease in parameters regarding the number (Nob) and perimeter of osteoblasts (ObPm) was observed, although in a nonstatistically significant matter. Parameters that express the remaining graft material (GrV/TV, GrAr,) showed a statistically significant decrease between 3 and 6 weeks, and the number of osteoclasts was increased in a statistically significant matter. The parameter that express the remaining fibrous connective tissue (FbAr) showed a decrease between 3 and 6 weeks, although in a nonstatistically significant matter.

Based on the above-mentioned findings, it can be concluded that there was an increased amount of newly formed mineralized bone with time with statistically significant differences between the time periods. In parallel, statistical differences were found regarding the gradual resorption of the graft material with time.

DISCUSSION

Bone grafting in implant dentistry arose from clinical need about 30 years ago, and implant surgeons have in their armamentarium a wide variety of grafting materials of biologic and/or synthetic origin.46 As different types of grafting materials present different resorption characteristics, there is a question as to whether the long-term presence of residual graft particles may affect the quality of the regenerated bone, which is of paramount importance in successful implant therapy.^{12,47} The presence of residual graft particles might interfere with normal bone healing and bone remodeling, affects the trabecular architecture of the bone, and it is possible to decrease bone-toimplant contact.¹ In a systematic review by Chan et al,¹ the authors reported conflicting results with the use of xenografts, with changes in the percentage of vital bone ranging from -22% (decrease) to 9.8% (increase), whereas considerable residual HA and xenograft particles (15%-36%) remained at a mean of 5.6 months after socket augmentation procedures. Eggli et al⁴⁸ in a case control study reported a TCP resorption of 85% compared with 5.4% for HA 6 months after implantation in cancellous bone in rabbits. Galindo-Moreno et al,49 evaluating bone core biopsies taken at 6 months after sinus grafting reported minimal xenogeneic graft absorption at this time point, whereas a similar study⁵⁰ showed that HA particles of bovine or synthetic origin were observed in sinus biopsy cores 12 months after grafting. In contrast, the pure phase β -TCP seems to be completely resorbed simultaneous with bone formation and is replaced by vital host bone without residual graft particles within 6 to 12 months.^{11,13} Artzi et al⁵¹ found total resorption of β -TCP particles compared with inorganic bovine bone 24 months postsurgery in a canine model.

The grafting material used in this study was Fortoss Vital, a biphasic synthetic bone graft consisting of β-TCP in a CS matrix. It acts as an osteoconductive scaffold for bony proliferation as it is slowly resorbed by osteoclastic activity and substituted by living bone cells that grow directly in contact with the material. One of the most influential factors in the resorption process of β -TCP has been found to be the macroporosity and microporosity that promotes the ingrowth of blood vessels and enables osteocyte dendrites to infiltrate the micropores. The CS matrix is pyrogen-free and bacteriostatic, creating a nano-porous cell occlusive membrane that prevents the early stage invasion of unwanted soft tissue cells. The product forms a, simple to use, moldable cohesive paste that sets to form a hard, yet resorbable, osteoconductive bone graft material. In this experimental study, this biomaterial displayed excellent handling characteristics as it formed an easy to apply moldable paste that turned into a stable hard form *in situ*. Our study confirms the biocompatibility of Fortoss Vital, as no inflammatory response was observed and no fibrosis was developed between the graft particles and the bone. Moreover, our results showed that β -TCP/CS can promote new bone formation in parallel with graft resorption. Studying the histomorphometric parameters, significant results were observed with 26.28% and 38.47% median values for new bone volume at 3 and 6 weeks, respectively after implantation and 4.54% and 1.67% remaining graft volume, respectively at the same time points.

In 2009, Podaropoulos et al¹¹ evaluated Fortoss Vital in comparison with pure β -TCP in surgically prepared bone defects on the iliac crest of Beagle dogs. The authors reported that the use of β-TCP/CS produced significantly more vital bone fill and preserved bone dimensions compared with the use of β-TCP alone at 4 months after implantation. The remaining graft volume at 4 months in the β -TCP/CS group was measured at 21.62%, which is in contrast to our findings (1.67% at 6 weeks). This marked difference may be attributed to the different animals used, as bone healing seems to vary widely between different species and also to the different type of bone where the defect was created. It is of great importance that this study and the study by Podaropoulos et al¹¹ evaluated the same β -TCP material provided by the same manufacturer. That means that any differences to the above findings cannot be ascribed to manufacturing variables of β -TCP such as processing, mixing, or sintering that may affect the material's mechanical and biological behavior.33 It has to be stated that a common confounding factor in generic studies that compare pure β -TCP with other biphasic calcium phosphate materials is that they test grafts from different companies, so that the β -TCP contained in each tested commercially available material may vary in porosity or geometry so that they performed in a different way.

Fortoss Vital has been also evaluated in the surgical treatment of periodontal intrabony defects. Sukumar et al³⁴ in a clinical study showed that the treatment with β -TCP/CS led to a significantly favorable clinical improvement with reduction of probing depth and gain in clinical attachment level 2 years after surgery. The authors reported that the specific graft material was easy to use and offered the possibility to treat periodontal intrabony defects spanning more than 2 teeth, the use of a membrane was not required, thus reducing surgical time and cost. In a randomized controlled clinical trial, Stein et al⁵² showed that the clinical benefits of β -TCP/CS were equivalent to autogenous bone spongiosa and superior to open flap debridement for the treatment of periodontal intrabony defects at 12 months posttreatment.

Other recent studies have also attempted to assess the effectiveness of β -TCP/CS synthetic grafts in bone surgery, reporting positive results. Yang et al⁵³ evaluated the performance of a synthetic β -TCP/CS graft in a sheep vertebral bone defect model with microcomputer tomography (micro-CT) analysis, histological examination, histomorphometry, and mechanical testing under compression. The authors showed the bone regenerative capacity and the biodegradation properties of the material at 8, 16, and 36 weeks postimplantation. Smeets et al³⁵ used synthetic β -TCP/CS with a negative surface charge (negative ZPC) for sinus floor augmentation. Six months postoperatively, a core biopsy was taken before implant placement, and the authors analyzed bone neo-formation and graft resorption by histology, bone density by CT, and measured the activity of voltage-activated calcium currents of osteoblasts and surface charge effects. They reported that the β -TCP/CS material was biocompatible and replaced by new mineralized bone after being resorbed completely, whereas the negative surface charge of the graft was found to be favorable for bone regeneration and osseointegration of dental implants.

CONCLUSION

This study demonstrated that Fortoss Vital is biocompatible, possesses osteoconductive properties, and can support new bone formation when implanted in critical-size cranial defects in rabbits. The biodegradation of the material with time is also documented. Our data add to the current knowledge on the dynamics of resorption and bone replacement by synthetic biphasic grafts composed of β -TCP/CS, and this experiment can serve as a pilot study and referral for future experimental and clinical research.

DISCLOSURE

The authors claim to have no financial interest in any company or any of the products mentioned in this article.

ACKNOWLEDGMENTS

The authors wish to thank Dr. Antonis Galanos, BSc, PhD for his valuable statistical advice and analysis. The authors claim to have not received funding for this work from any of the following organizations: National Institutes of Health (NIH), Wellcome Trust, Howard Hughes Medical Institute (HHMI), and others.

References

1. Chan HL, Lin GH, Fu JH, et al. Alterations in bone quality after socket preservation with grafting materials: A systematic review. *Int J Oral Maxillofac Implants.* 2013;28:710–720.

2. Araújo MG, Lindhe J. Dimensional ridge alterations following tooth extraction. An experimental study in the dog. *J Clin Periodontol.* 2005;32:212–218.

3. Wang HL, Tsao YP. Mineralized bone allograft-plug socket augmentation: Rationale and technique. *Implant Dent.* 2007;16:33–41.

4. Keith JD Jr, Salama MA. Ridge preservation and augmentation using regenerative materials to enhance implant predictability and esthetics. *Compend Contin Educ Dent.* 2007;28:614–621.

5. Smith RB, Tarnow DP. Classification of molar extraction sites for immediate dental implant placement: Technical note. *Int J Oral Maxillofac Implants.* 2013;28: 911–916.

6. Pagni G, Pellegrini G, Giannobile WV, et al. Postextraction alveolar ridge preservation: Biological basis and treatments. *Int J Dent.* 2012;2012:151030.

7. Wang HL, Kiyonobu K, Neiva RF. Socket augmentation: Rationale and technique. *Implant Dent.* 2004;13:286–296.

8. Darby I, Chen S, De Poi R. Ridge preservation: What is it and when should it be considered. *Aust Dent J.* 2008;53: 11–21.

9. Misch CM. Autogenous bone: Is it still the gold standard? *Implant Dent.* 2010;19:361.

10. Faratzis G, Leventis M, Chrysomali E, et al. Effect of autologous platelet-rich plasma in combination with a biphasic synthetic graft material on bone healing in

critical-size cranial defects. *J Craniofac Surg.* 2012;23:1318–1323.

11. Podaropoulos L, Veis AA, Papadimitriou S, et al. Bone regeneration using beta-tricalcium phosphate in a calcium sulfate matrix. *J Oral Implantol.* 2009; 35:28–36.

12. Horváth A, Mardas N, Mezzomo LA, et al. Alveolar ridge preservation. A systematic review. *Clin Oral Investig.* 2013;17:341–363.

13. De Coster P, Browaeys H, De Bruyn H. Healing of extraction sockets filled with BoneCeramic® prior to implant placement: Preliminary histological findings. *Clin Implant Dent Relat Res.* 2011; 13:34–45.

14. Ackermann KL. Extraction site management using a natural bone mineral containing collagen: Rationale and retrospective case study. *Int J Periodontics Restorative Dent.* 2009;29:489–497.

15. lasella JM, Greenwell H, Miller RL, et al. Ridge preservation with freeze-dried bone allograft and a collagen membrane compared to extraction alone for implant site development: A clinical and histologic study in humans. *J Periodontol.* 2003;74: 990–999.

16. Horowitz RA, Mazor Z, Miller RJ, et al. Clinical evaluation alveolar ridge preservation with a beta-tricalcium phosphate socket graft. *Compend Contin Educ Dent.* 2009;30:588–590.

17. El-Chaar ES. Demineralized bone matrix in extraction sockets: A clinical and histologic case series. *Implant Dent.* 2013;22:120–126.

18. Palti A, Hoch T. A concept for the treatment of various dental bone defects. *Implant Dent.* 2002;11:73–78.

19. Harel N, Moses O, Palti A, et al. Long-term results of implants immediately placed into extraction sockets grafted with β -tricalcium phosphate: A retrospective study. *J Oral Maxillofac Surg.* 2013;71: e63–e68.

20. Nery EB, Lynch KL, Hirthe WM, et al. Bioceramic implants in surgically produced infrabony defects. *J Periodontol.* 1975;46:328–347.

21. de Groot K. Bioceramics consisting of calcium phosphate salts. *Biomaterials*. 1980;1:47–50.

22. de Groot K. Ceramics of calcium phosphates: Preparation and properties. In: de Groot K, ed. *Bioceramics of Calcium-phosphate*. Boca Raton, FL: CRC Press; 1983:99–114.

23. Knabe C, Koch C, Rack A, et al. Effect of beta-tricalcium phosphate particles with varying porosity on osteogenesis after sinus floor augmentation in humans. *Biomaterials*. 2008;29:2249–2258.

24. Brkovic BM, Prasad HS, Konandreas G, et al. Simple preservation

of a maxillary extraction socket using betatricalcium phosphate with type I collagen: Preliminary clinical and histomorphometric observations. *J Can Dent Assoc.* 2008;74: 523–528.

25. Trisi P, Rao W, Rebaudi A, et al. Histologic effect of pure-phase beta-tricalcium phosphate on bone regeneration in human artificial jawbone defects. *Int J Periodontics Restorative Dent.* 2003;23:69–77.

26. Fujita R, Yokoyama A, Kawasaki T, et al. Bone augmentation osteogenesis using hydroxyapatite and beta-tricalcium phosphate blocks. *J Oral Maxillofac Surg.* 2003;61:1045–1053.

27. Chazono M, Tanaka T, Komaki H, et al. Bone formation and bioresorption after implantation of injectable beta-tricalcium phosphate granules-hyaluronate complex in rabbit bone defects. *Biomed Mater Res.* 2004;70:542–549.

28. Kondo N, Ogose A, Tokunaga K, et al. Bone formation and resorption of highly purified beta-tricalcium phosphate in the rat femoral condyle. *Biomaterials*. 2005;26:5600–5608.

29. Zijderveld SA, Zerbo IR, van den Bergh JP, et al. Maxillary sinus floor augmentation using a beta-tricalcium phosphate (Cerasorb) alone compared to autogenous bone grafts. *Int J Oral Maxillofac Implants.* 2005;20:432–440.

30. Asvanund P, Chunhabundit P. Alveolar bone regeneration by implantation of nacre and B-tricalcium phosphate in guinea pig. *Implant Dent.* 2012;21:248–253.

31. Luvizuto ER, Queiroz TP, Margonar R, et al. Osteoconductive properties of β -tricalcium phosphate matrix, polylactic and polyglycolic acid gel, and calcium phosphate cement in bone defects. *J Craniofac Surg.* 2012;23:e430–e433.

32. Zhao J, Watanabe T, Bhawal UK, et al. Transcriptome analysis of β -TCP implanted in dog mandible. *Bone*. 2011;48: 864–877.

33. Hannink G, Arts JJ. Bioresorbability, porosity and mechanical strength of bone substitutes: What is optimal for bone regeneration? *Injury*. 2011;42(suppl 2): S22–S25.

34. Sukumar S, Drízhal I, Paulusová V, et al. Surgical treatment of intrabony defects with calcium sulfate in combination with beta-tricalcium phosphate: Clinical observations two years post-surgery. *Acta Medica (Hradec Kralove).* 2011;54:13–20.

35. Smeets R, Kolk A, Gerressen M, et al. A new biphasic osteoinductive calcium composite material with a negative Zeta potential for bone augmentation. *Head Face Med.* 2009;5:13.

36. Sottosanti J. Calcium sulfate: An aid to periodontal, implant and restorative therapy. *J Calif Dent Assoc.* 1992; 20:45–46. 37. Sottosanti JS. Aesthetics extractions with calcium sulfate and the principles of guided tissue regeneration. *Pract Periodontics Aesthet Dent.* 1993;5:61–69.

38. Thomas MV, Puleo DA, Al-Sabbagh M. Calcium sulfate: A review. *J Long Term Eff Med Implants.* 2005;15:599–607.

39. Anson D. Using calcium sulfate in guided tissue regeneration: A recipe for success. *Compend Contin Educ Dent.* 2000;21:365–370, 372–373, 376.

40. Pecora G, Andreana S, Margarone JE III, et al. Bone regeneration with a calcium sulfate barrier. *Oral Surg Oral Med Oral Pathol Oral Radiol Endod.* 1997;84: 424–429.

41. Schenk RK. Bone regeneration: Biologic basis. In: Buser D, Dahlin C, Schenk RK, eds. *Guided Bone Regeneration in Implant Dentistry*. London, United Kingdom: Quintessence; 1995:49–100.

42. Cooper JJ, Hunt JA. The significance of zeta potential in osteogenesis. In: Society for Biomaterials, eds. *Transactions of the 31st Annual Meeting for Biomaterials*. Pittsburgh, PA: Society for Biomaterials; 2006:592.

43. Eleftheriadis E, Leventis MD, Tosios KI, et al. Osteogenic activity of β -tricalcium phosphate in a hydroxyl sulphate matrix and demineralized bone matrix: A histological study in rabbit mandible. *J Oral Sci.* 2010;52:377–384.

44. Dodde R II, Yavuzer R, Bier UC, et al. Spontaneous bone healing in the rabbit. *J Craniofac Surg.* 2000;11:346–349.

45. Kruse A, Jung RE, Nicholls F, et al. Bone regeneration in the presence of a synthetic hydroxyapatite/silica oxidebased and a xenogeneic hydroxyapatitebased bone substitute material. *Clin Oral Implants Res.* 2011;22:506–511.

46. Urist MR, O'Connor BT, Burwell RG. Preface. In: Urist MR, O'Connor BT, Burwell RG, eds. *Bone Grafts, Derivatives, and Substitutes*. Oxford, United Kingdom: Butterworth-Heinemann; 1994:xi-xii.

47. Mailath-Pokorny G. Surgical perspectives for compromised bone. In: Watzek G, ed. *Implants in Qualitatively Compromised Bone*. London, United Kingdom: Quintessence; 2004:67–94.

48. Eggli PS, Müller W, Schenk RK. Porous hydroxyapatite and tricalcium phosphate cylinders with two different pore size ranges implanted in the cancellous bone of rabbits. A comparative histomorphometric and histologic study of bony ingrowth and implant substitution. *Clin Orthop Relat Res.* 1988;232:127–138.

49. Galindo-Moreno P, Avila G, Fernández-Barbero JE, et al. Clinical and histologic comparison of two different composite grafts for sinus augmentation: A pilot clinical trial. *Clin Oral Implants Res.* 2008;19:755–759. 50. Artzi Z, Nemcovsky CE, Tal H, et al. Histopathological morphometric evaluation of 2 different hydroxyapatite-bone derivatives in sinus augmentation procedures: A comparative study in humans. *J Periodontol.* 2001;72:911–920.

51. Artzi Z, Weinreb M, Givol N, et al. Biomaterial resorption rate and healing site morphology of inorganic bovine bone and beta-tricalcium phosphate in the canine: A 24-month longitudinal histologic study and morphometric analysis. *Int J Oral Maxillofac Implants.* 2004;19: 357–368.

52. Stein JM, Fickl S, Yekta SS, et al. Clinical evaluation of a biphasic calcium composite grafting material in the treatment of human periodontal intrabony defects: A 12-month randomized controlled clinical trial. *J Periodontol.* 2009; 80:1774–1782.

53. Yang HL, Zhu XS, Chen L, et al. Bone healing response to a synthetic calcium sulfate/ β -tricalcium phosphate graft material in a sheep vertebral body defect model. *J Biomed Mater Res B Appl Biomater.* 2012;100:1911–1921.